

Original Research Article

Ossification of Superior Transverse Scapular Ligament: Incidence, Etiological Factors and Clinical Relevance

Raj Kishore Mahato^{1*}, Parineeta Suman²

¹Associate Professor, Department of Pharmacology, Velammal Medical College Hospital & Research Institute, Madurai, Tamilnadu-625009.

²Assistant Professor, Department of Anatomy, Velammal Medical College Hospital & Research Institute, Madurai, Tamilnadu-625009.

*Correspondence Email: raj_kishorek7@rediffmail.com

Received: 08/07//2013

Revised: 10/08/2013

Accepted: 12/08/2013

ABSTRACT

Introduction: The classic description of superior transverse scapular ligament (STSL) is a completely non-ossified single band and should be expected on average, in three-fourth of cases. Age, mechanical load, sex and genetic factors may be responsible for ossification of STSL. Variations in the STSL and the suprascapular notch are the most recognized possible predisposing factors for suprascapular nerve entrapment.

Aims: The present study was intended to document and compare the incidence of ossification of STSL in dry scapulae, to elucidate the reasons of ossification of STSL and to discuss its clinical significance.

Materials and methods: The present study was carried out on 122 (Right 64, Left 58) dried human scapulae of unknown sex.

Results: Macroscopic examination revealed that 4.92% scapulae had completely ossified STSL and 10.65% had partial ossification.

Conclusion: Incidence of ossification of STSL varies in different populations. Ossification may be influenced by age, mechanical load on ligament, sex and genetic factors and can be one of the risk factors for suprascapular entrapment neuropathy. So these facts should be considered while dealing with a case of painful shoulder.

Keywords: Ossification, Enthesis, Scapula, Superior transverse scapular ligament, Suprascapular nerve entrapment.

INTRODUCTION

The scapula is a large, flat, triangle bone almost completely clothed with muscles. Its superior border is separated laterally from the base of coracoid process by the suprascapular notch. The superior transverse scapular ligament (STSL) bridges this notch and forms an osteofibrous foramen through which suprascapular nerve travels. Suprascapular artery and vein usually pass over the ligament. ^[1-3] The superior transverse scapular ligament is a thin flat substantial band attached laterally to the base of the coracoid process and medially to the lateral wall of the suprascapular notch. ^[1, 3] The classic description of STSL is a completely nonossified single band and should be expected on average, in three-fourth of cases. ^[4]

The suprascapular notch is frequently bridged by bone rather than a ligament, converting it into a bony foramen in some animals. ^[5] But in human, the STSL is sometimes ossified. ^[1, 6] The bony bridges are seen more often with increasing age suggesting that they may be related to enthesopathic effect.^[7] The documented variation of STSL includes calcification, partial or complete ossification and multiple bands.^[4] Variations in the STSL and the suprascapular notch are the most recognized possible predisposing factors for suprascapular nerve entrapment. Suprascapular nerve entrapment neuropathy has also been described in clinical scenario without a visible ossification of STSL.^[9] This is characterised by weakness of abduction and external rotation of the arm due to supraspinatus and infraspinatus muscle denervation, atrophy of these muscles and is frequently accompanied by ill-defined dull or burning pain on the posterolateral aspect of shoulder which exaggerate on activity. In some cases the pain radiates to the ipsilateral extremity, the side of the neck or the front of the chest. ^{[10,} 11]

Many research workers have reported that incidence of ossification of STSL vary in different population and is associated with suprascapular nerve entrapment but did not comment on the reasons of its ossification. In India very few data on ossification of STSL are available. So, proposal of this study was to document and compare the incidence of ossification of STSL in dry scapulae, to elucidate the reasons of ossification of STSL and to discuss its clinical significance.

MATERIALS AND METHODS

The present study was carried out on 122 (Right-64, Left-58) dried human scapulae of unknown sex obtained from Department of Anatomy, Velammal Medical College Hospital & Research Institute, Madurai, Tamilnadu and SVS Medical College, Mahabubnagar, Andhra Pradesh. Each scapula was observed for the presence of ossification (complete/partial) of the superior transverse scapular ligament. Representative photograph of ossified STSL were taken using digital camera (sony 16 megapixel). The scapulae with bilaterally damaged superior margin were excluded from the study.

RESULTS

Macroscopic examination revealed that 6 out of 122 (4.92%) (2-right side, 4left side) scapulae had completely ossified STSL (Fig. 1 & 2) and 13 out of 122 (10.65%) (8-right side, 5-left side) had partial ossification (Fig. 3-6). Among completely ossified (6), 33.33% on right, 66.67% on left side and among partially ossified STSL (13), 61.54% on right side, 38.46% on left side. 103 (84.43 %) scapulae were found with no ossified STSL.

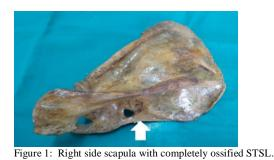

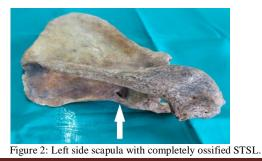

International Journal of Health Sciences & Research (www.ijhsr.org) Vol.3; Issue: 9; September 2013

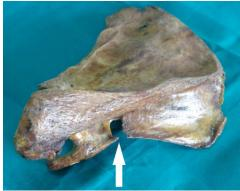

Figure 3: Right side scapula with partially ossified STSL.

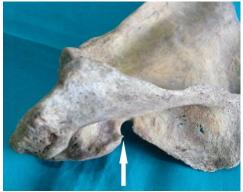

Figure 5: Right side scapula with partially ossified STSL.

DISCUSSION

The ossification of STSL is multifactorial and its incidence varies in different populations as shown in Table no.-1. In the present study we found 4.92% incidence of completely ossified STSL which is close to the report of Dunkelgrun ^[12] et al. (5%). Silva et al. ^[13] have reported 30.76% incidence which is quite high as compared to our study (4.92%). Gray DJ^[14] found 6.34% (73 in 1151) suprascapular foramen but no foramen in 87 Indian scapulae. In some population complete ossification of STSL was very rare for e.g. in Alaskan Eskimos-0.3%, native American-

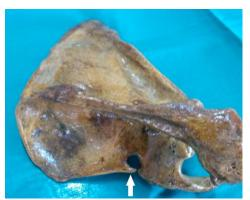

Figure 4: Left side scapula with partially ossified STSL.

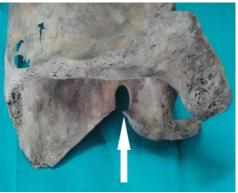

Figure 6: Left side scapula with partially ossified STSL.

2.1-2.9%. ^[7] Osuagwu *et al.* ^[9] reported a case of complete ossification of STSL in Nigerian male adult. Khan ^[5] & Das *et al.* ^[15] also have reported cases of complete ossification of STSL in Indian population. We also observed the scapulae with partial ossification of STSL and found the incidence 10.65% which is more than the report of Edelson ^[6] (8.1%) but less than the report of Ticker *et al.* ^[4] (18%), Dunkelgrun *et al.* ^[12] (12%), Polguej *et al.* ^[16] (23.3%). Other authors like Natsis *et al.* ^[17], Sinkeet *et al.* ^[18], Silva *et al.* ^[13], S D Jadhav *et al.* ^[19], Kalpana T *et al.* ^[20] did not include this aspect in their studies.

S	Authors	Incidence of ossification in %		No. of specimen	Country
no.		Complete	Partial	studied	
1	Natsis et al. ^[17]	7.3		423	Germany
2	Edelson et al. ^[6]	3.7	8.1	1000	America
3	Dunkengrun et al. [12]	5	12	623	America
4	Polguej et al. ^[16]	7.0	23.3	86	Poland
5	Sinkeet et al. [18]	2.9		138	Kenya
6	Ticker et al. ^[4]	5	18	79	America
7	Silva et al. ^[13]	30.76		221	Brazil
8	S D Jadhav et al. ^[19]	10.57		350	India (Maharashtra)
9	Kalpana T <i>et al</i> . ^[20]	2.0		100	India (Manipur)
10	Present study	4.92	10.66	122	India (Andhra Pradesh)

 Table-1: Incidence of ossification of superior transverse scapular ligament in different populations.

Most of the research papers only analyze the association of ossified STSL with suprascapular nerve entrapment neuropathy rather than to explain the reason for its ossification. In this study we focused and elucidated the etiological factors like age, mechanical load on ligament, sex and genetic factors responsible for ossification of STSL. For better understanding the role of these factors in ossification of this ligament, a brief about structure of enthesis (site of attachment) is needed. Enthesis, a connecting link between the bone and the ligament consists of four zones of tissue: pure dense fibrous connective tissue, uncalcified fibrocartilage, calcified fibrocartilage and bone. (Figure-7) Typically, the fibrous area is the most superficial or distal part of the enthesis.^[21]

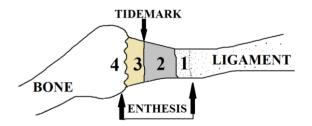

Figure 7: Sketch diagram showing structure of enthesis in limited sense.

Change in insertional angle between ligament/tendon and bone (extent of movement) is proportional to quantity (thickness) of uncalcified fibrocartilage(zone-2).

Physiological strength and loading of the ligament/tendon is proportional to thickness of calcified ligament (zone-3).

1-zone of dense fibrous connective tissue

2-zone of uncalcified fibrocartilage

3-zone of calcified fibrocartilage 4-part of bone

The amount of fibrocartilage varies between different ligaments, between two ends of same ligament and in the superficial and deep parts of the same attachment zone. ^[22] The fractional area of calcified fibrocartilage increases with age. ^[23] The calcified fibrocartilage that is considered to play a role in the ossification has been described in normal and abnormal ligaments and tendons. ^[24, 25] Thus it can be considered that incidence of ossification of STSL is

more in advanced age people. This is supported by the fact that bony bridges (complete ossification of STSL) are more often seen with increasing age suggesting its relation to enthesopathic changes.^[7]

Fibrocartilage entheses are typical attachment sites where joint movement creates a wide change in angle between the ligament/tendon and the bone. The primary role of the enthesis fibrocartilage is to dissipate stress concentration at the bony interface, promoting a gradual bending of ligament/tendon as the joint moves. The quantity of uncalcified fibrocartilage at an enthesis is well correlated to the extent of that movement occurs between ligament/tendon and bone. Movement is the mechanical stimulus that triggers the metaplasia of fibroblasts to fibrocartilage cells.^[24, 26, 27] The thickness of the zone of calcified fibrocartilage and the extent of the interface that it provides for the bone may be related to the physiological strength and loading of the ligament/tendon.^[28]

The STSL simply connecting two areas of same bone and having no direct attachment to any moving joint, has fibrocartilage entheses due to complex muscular, fascial and bony architecture of scapula - a bone that is liable to be deformed by the mechanical loads imposed on it by movements of the shoulder and upper extremity. It is a basic mechanical principle that stresses concentrations, in a highly complicated shaped structure focus on areas where there are deep indentations or protrusions. So during shoulder and upper extremity movements the muscles (specially supraspinatus and its fascia which is attached with STSL) contraction is likely to cause torsion of the upper part of the scapula. Such twisting movements can create significant stress concentrations at the STSL entheses and even lead to small changes in insertional angle at both ends of the ligament. Near the medial margin of suprascapular notch, superior border of scapula also gives origin to omohyoid which is though muscle weak. on contraction contributes to stress concentration at STSL due to its closeness to the ligament. The lateral end of STSL is also blend with the conoid part of coracoclavicular ligament, so force acting on coracoclavicular ligament is transmitted to STSL. Even in the absence of any connection between these two ligaments

forces acting on coracoid process are indirectly transmitted to STSL due to its attachment to the base of coracoid process. This also adds to stress concentration at STSL lateral enthesis. ^[1, 3, 15, 29] The zonal arrangement of tissue (2 zones of fibrocartilage between ligament and bone) contributes to stress dissipation at entheses and may reflect a gradual change in mechanical properties from ligament to bone. ^[30] The fibrocartilage inhibits bone resorption or spread of mineralization into fibrous tissue. ^[24] Abnormal biomechanical forces can lead to a marked thickening of the zone of fibrocartilage and its eventual conversion to bone. ^[30] This can be supported by Scapinelli's ^[31] report that fibrocartilaginous nodule develop bv metaplasia of the ligamentum nuchae of man in regions of great mobility, where the ligament is pressed against vertebral spines during neck flexion. They become calcified and are replaced by bone.^[30]

The bony spurs (enthesophytes/osteophytes) are bony outgrowths that extend from bone to soft tissue of a ligament/tendon at its enthesis and represent a skeletal response to stress. Bony spurs surrounded by extra-cellular matrix rich in type II collagen and aggrecan suggest that the method of ossification in STSL is endochondral. They can occur in association with high levels of physical activity, are more common with increasing age and are more frequently found in male than female. ^[3, 32] Rasmussen ^[33] et al. reported that fibrocartilage developed from fibrous tissue in the os penis of rat and calcified with age under the influence of androgens. Glucksmann & Cherry ^[34] have shown that testosterone administered to female rats induces the development of an os clitoridis containing fibrocartilage. Hrdlicka^[7] in his work has mentioned that bony bridges are found more in Caucasian male. These findings indicate that male

predominance in ossification of ligaments may have some endocrinal basis and application of same for STSL ossification can be the topic for further research. Some individuals have greater tendency to form bone than others, both at the margins of joints and at the entheses. Such individuals form bone at the levels of mechanical stress that do not trigger comparable osteogenesis in others due to their genetic predisposition to more bone formation. ^[32] Cohen ^[35] *et al.* have described а familial case calcification of STSL causing entrapment neuropathy of the suprascapular nerve affecting both father and son, suggesting that the ossification of STSL may have a genetic basis.

The STSL is the only part of osteofibrous suprascapular foramen which is directly linked to suprascapular nerve entrapment. Possibly the nerve is compressed by the ligament. Chances of compression are more when the STSL is ossified. ^[12, 15] The ossified STSL can be a risk factor at surgical exploration during [4] suprascapular nerve decompression. Therefore it should be assessed correctly. The electrophysiological studies and MRI should always be used when clinical findings suggest entrapment of the suprascapular nerve. ^[10] The patient of suprascapular nerve dysfunction without muscle atrophy or evidence of a spaceoccupying lesion is usually prescribed nonoperative treatment consisting of painmanagement, relative rest, followed by physiotherapy. After three-four months, if symptoms persist, operative the decompression of the nerve is advocated. ^{[10,} 111

There are some limitations to this study. Because of the use of dry bones, the effects of other soft tissue structures on suprascapular nerve could not be evaluated as well as clinical history of patients was not available. Therefore the person with ossified STSL might have suprascapular nerve entrapment neuropathy but without these details, it is hard to say that person had suprascapular nerve entrapment neuropathy. Since the present study was performed with a limited number of dry scapulae, more clinical, radiological, histological and cadaveric studies need to be done.

CONCLUSION

Incidence of ossification of STSL varies in different populations and may be influenced by age, mechanical load on ligament, sex and genetic factors. The ossification of STSL can be one of the risk factors for suprascapular entrapment neuropathy. So these facts should be in the mind of clinicians, radiologists and surgeons while dealing with a case of painful shoulder.

ACKNOWLEDEMENT

We sincerely thank the Department of Anatomy, Velammal Medical College Hospital & Research Institute, Madurai, Tamil Nadu and SVS Medical College, Mahabubnagar, Andhra Pradesh for granting permission to carry out the work.

REFRENCES

- Standring S, ed. Gray's Anatomy. 40th Ed., New York, Churchill Livingstone. 2008; p.794-821.
- Yang H J, Gil Y C, Jin J D, Ahn S V, Lee H Y. 2012. Topographical anatomy of the suprascapular nerve and vessels at the suprascapular notch. Clin Anat. 25(3):359-65.
- 3. B. Moriggl, P. Jax, S. Milz, A. Buttner and M. Benjamin. 2001. Fibrocartilage at the entheses of the suprascapular (superior transverse scapular) ligament of man-a ligament spanning two regions of a single bone. J. Anat. 199:539-545,
- Ticker, J. B.; Djurasovic, M.; Strauch, R. J.; April, E.W.; Pollock, R. G.; Flatow, E. L. & Bigliani, L.U. 1998.

The incidence of ganglion cysts and variations in anatomy along the course of the suprascapular nerve. J. Shoulder Elbow Surg. 7(5):472-8.

- 5. Khan, M. A. 2006. Complete ossification of the superior transverse scapular ligament in an Indian male adult. Int. J. Morphol. 24(2):195-6.
- 6. Edelson JG. 1995. Bony bridges and other variations of the suprascapular notch. J Bone Joint Surg Br. 77:505–6.
- Hrdlicka A. 1942. The scapula: visual observations. Am J Phys Anthropol. 29:73-94.
- A.Bayramoglu, D. Demiryurek, E. Tuccar, M. Erbil, M.M. Aldur, O. Tetik, M.N.Doral. 2003. Variations in anatomy at the suprascapular notch possibly causing suprascapular nerve entrapment: an anatomical study. Knee Surg Sports Traumatol Arthrosc. 11:393-398.
- Osuagwu, F. C; Inocemi, I. O. & Shokunbi, M. T. 2005. Complete ossification of the superior transverse scapular ligament in a Nigerian male adult. Int. J. Morphol. 23(2):121-2.
- Th. Fabre, C. Piton, G. Leclouerec, F. Gervais-Delion, A. Durandeau. 1999. Entrapment of the suprascapular nerve J Bone Joint Surg Br. 81-B(3): 414-419.
- Martin SD, Warren RF, Martin TL, Kennedy K, O'Brien SJ, Wickiewicz TL. 1997. Suprascapular neuropathy: results of non-operative treatment. J Bone Joint Surg Am. 79:1159-1165.
- 12. Dunkelgrun M, Iesaka K, Park SS, Kummer FJ, and Zuckerman JD. 2003. Interobserver reliability and intraobserver reproducibility in suprascapular notch typing. Bull Hosp Joint Dis. 61:118-22.
- Silva, J. G.; Abidu-Figueiredo, M.; Fernandes, R. M. P.; Aureliano-Rafael, F.; Sgrott, E. A.; Silva, S. F. & Babinski, M. A. 2007. High Incidence of Complete Ossification of the Superior Transverse Scapular Ligament in Brazilians and its Clinical Implications Int. J. Morphol. 25(4):855-859.

- 14. Gray, D. J. 1942. Variations in the human scapulae. Am. J. Phys. Anthropol. 29:57-72.
- Srijit Das, Rajesh Suri, Vijay Kapur. 2007. Ossification of Superior Transverse Scapular Ligament and its Clinical Implications. Sultan Qaboos University Medical Journal. 7(2):157-160.
- PolgujM, JędrzejewskiKS, PodgórskiM, Topol M. 2011. Correlation between morphometry of the suprascapular notch and anthropometric measurements of the scapula. Folia Morphol (Warsz). 70(2):109–15.
- Natsis K, Totlis T, Tsikaras P, Appell HJ, Skandalakis P, Koebke J. 2007. Proposal for classification of the suprascapular notch: a study on 423 dried scapulas. Clin Anat. 20:135–9
- Sinkeet SR, Awori KO, Odula PO, Ogeng'o JA, Mwachaka PM. 2010. The suprascapular notch: its morphology and distance from the glenoid cavity in a Kenyan population. Folia Morphol (Warsz). 69:241–5.
- S D Jadhav, R J Patil, P P Roy, M P Ambali, M A Doshi, Rajeev R Desai.
 2012. Supra-scapular foramen in Indian dry scapulae. National Journal of Clinical Anatomy. 1(3):133-135.
- Kalpana Thounaojam, Renuca Karam, N. Saratchandra Singh. 2013. Ossification of transverse scapular ligament. Journal of Evolution of Medical & Dental Sciences. 2(12):1790-91.
- 21. M. Benjamin,H. Toumi,J. R. Ralphs,G. Bydder,T. M. Best and S. Milz. 2006. Where tendons and ligaments meet bone: attachment sites ('entheses') in relation to exercise and/or mechanical load. J. Anat. 208:471–490.
- 22. Evans, E. J., Benjamin, M. & Pemberton, D. J. 1990. Fibrocartilage in the attachment zones of the quadriceps tendon and patellar ligament of man. Journal of Anatomy. 171:155-162.
- 23. Bloebaum RD, Kopp DV. 2004. Remodeling capacity of calcified

fibrocartilage of the hip. Anat Rec A Discov Mol Cell Evol Biol. 279:736–739.

- 24. Cooper, R. R. & Misol, S. 1970. Tendon and ligament insertion. Journal of Bone and Joint Surgery. 52A:1-20.
- 25. Badi, M. H. 1972. Calcification and ossification of fibrocartilage in the attachment of the patellar ligament in the rat. Journal of Anatomy. 112:415-421.
- 26. Benjamin M, Evans EJ, Copp L. 1986. The histology of tendon attachments to bone in man. Journal of Anatomy. 149:89-100.
- 27. Benjamin M, Ralphs JR. 1998. Fibrocartilage in tendons and ligaments

 an adaptation to compressive load. J Anat. 193:481–494.
- 28. Gao J, Messner K. 1996. Quantitative comparison of soft tissue bone interface at chondral ligament insertions in the rabbit knee joint. Journal of Anatomy. 188:367-373.
- 29. Gardner E, Gray J, O'rahilly R . 1953. Prenatal development of the human

shoulder and acromioclavicular joints. American Journal of Anatomy. 92:219-276.

- M. Benjamin And E. J. Evans. 1990. Research Review Fibrocartilage. J. Anat. 171:1-15.
- 31. Scapinelli, R. 1963. Sesamoid bones in the ligamentum nuchae of man. Journal of Anatomy. 97:417-422.
- 32. Rogers J, Shepstone L, Dieppe P 1997. Bone formers: osteophyte and enthesophyte formation are positively associated. Ann Rheum Dis. 56:85–90.
- Rasmussen, K. K., Vilmann, H. & Juhl, M. 1986. Os penis of the rat. V. The distal cartilage process. Acta anatomica. 125:208-212.
- 34. Glucksmann, A. & Cherry, C. P. 1972. The hormonal induction of an os clitoridis in the neonatal and adult rat. Journal of Anatomy. 112:223-231.
- 35. Cohen, S. B.; Dnes,D.M.& Moorman, C.T. 1997. Familial calcification of the superior transverse scapula ligament causing neuropathy. Clin. Orthop. Rel. Res. 334:131-5.

How to cite this article: Mahato RK, Suman P. Ossification of superior transverse scapular ligament: incidence, etiological factors and clinical relevance. Int J Health Sci Res. 2013;3(9):14-21.
