International Journal of Health Sciences and Research

ISSN: 2249-9571 www.ijhsr.org

Case Report

A Rare Case of Ruptured Koch's Liver Abscess

Prakash Dharaviaparmar¹, Jignesh Dave², Mayank Vekariya³, Ketan Pandya¹

¹Resident (General Surgery), ²Associate Professor (General Surgery), ³Assistant Professor (General Surgery), P.D.U. Medical College, Rajkot.

Corresponding Author: Prakash Dharaviaparmar

Received: 03/04/2016 Revised: 14/05/2016 Accepted: 22/05/2016

ABSTRACT

Introduction: Tuberculous liver abscess is very rarely seen with a prevalence of only 0.34%. Due to non-specific signs, symptoms and imaging features, diagnosis of tuberculous liver abscess is rarely

Discussion: Hepatic tuberculosis is an uncommonly reported condition. It is rare even in countries where tuberculosis is endemic. The clinical diagnosis of this entity is rarely made before aspiration or histopathological examination as it has nonspecific clinical and imaging features and it is also rare. Only few cases of ruptured tuberculous liver abscesses have been reported in the literature. In our case following drainage of the abscess the patient responded well to the anti-tuberculous chemotherapy. So even though amoebic and pyogenic liver abscess are more common, the possibility of tuberculous liver abscess should always be considered if patient has findings suggestive of active or healed tuberculosis like calcified per portal and per pancreatic lymph nodes and lung lesions.

Conclusion: Though tuberculous liver abscess is very rare, it should be considered as a one of the differential diagnosis for liver abscess. It's clinical diagnosis rarely made before aspiration or histopathological examination due to nonspecific clinical and imaging features and it is also rare. So diagnosis is delayed and patient directly may present with complications like rupture, secondary infection.

Key Words: Liver abscess, Tuberculosis, Rupture, peritoneum, pleura.

INTRODUCTION

Tuberculous liver abscess is very rarely seen with a prevalence of only 0.34% in patients with hepatic tuberculosis. [1] Due to non-specific signs, symptoms and imaging features, diagnosis of tuberculous liver abscess is rarely made before aspiration or histopathology. [2] We are presenting a rare case of tuberculous liver abscess with rupturing in peritoneum tuberculous peritonitis localised rupture in right pleura.

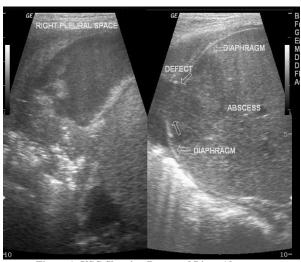

Figure 1: USG Showing Ruptured Liver Abscess

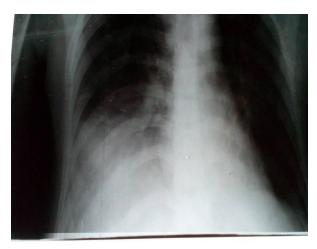

Figure 2: CXR shows opacity in right pleura S/o rupture of liver abscess in pleura.

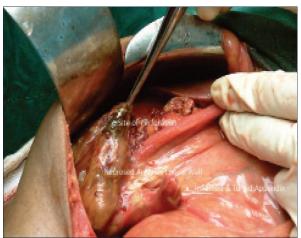

Figure 3: shows intra operative finding.

Presentation of Case

A 40 year male patient working as a labourer coming from lower socioeconomic class admitted with complain of pain in abdomen, cough and anorexia since month. Breathlessness, abdominal distention, vomiting were since 2days. investigations Blood were done. Ultrasonography of abdomen was s/o hepatomegaly with 16x15 cm liver abscess in Right lobe (aspirable) with defect noted in right dome of diaphragm with collection in right sided pleura as shown in figure 1. Chest X-ray PA view shows opacity in right pleura as shown in figure 2. Computed Tomography abdomen of was hepatomegaly with large well defined cystic rim enhancing lesion of 18x16x18 cm noted in right lobe of liver s/o liver abscess. Defect of approximately 12mm noted in superior wall of abscess with localized

rupture in sub diaphragmatic region and in peritoneum. Mild free fluid was noted. for emergency was posted exploratory laparotomy. On exploration there was a large abscess in superior surface of right lobe in 5th and 8th segment of liver with localized collection and adhesions with diaphragmatic surface as shown in figure 3. There was a single approx 1x1 cm size of rent in right diaphragm which was closed with prolene. Approx. 1 liter pus drained from abscess with thorough wash given. Pus was sent for culture and Acid fast bacilli (AFB). On Right side Inter-costal drain (ICD) was inserted in the 5th Inter-costal space in anterior axillary line. Three abdominal drains one in abscess cavity, second in subhepatic space and third in pelvis were kept and fixed. Postoperative period was uneventful. Pus for AFB was come positive so patient was started on Antituberculous therapy (ATT). Patient respond well to ATT and doing well at present.

DISCUSSION

tuberculosis Hepatic uncommonly reported condition and occurs micro and macronodular Micronodular TB is seen in the form of nodules of 0.5 to 2 mm diameter in size. Macro - nodular form of tuberculosis probably spreads to the liver from the par aortic or portal nodes via the portal vein or hepatic artery. [3] Tuberculous liver abscess is uncommon even in countries where tuberculosis is endemic. The clinical diagnosis of this entity is rarely made before aspiration or histopathology as it has nonspecific clinical and imaging features and it is also rare. Even in developing countries like India where tuberculosis is so common, diagnosis of tuberculous liver abscess is usually not considered. Amoebic and pyogenic abscesses are more common. The diagnosis of tuberculous liver abscess has been made in the majority of cases at laparotomy due to non-detection mycobacteria in the percutaneous liver aspirate. [4] Alternatively, acid fast bacilli can be demonstrated in the fluid obtained from the abscess, as seen in our case but the results may be negative. Only few cases of ruptured tuberculous liver abscesses have been reported in the literature. [5-7] Jain et al reported a case in which a tuberculous liver abscess ruptured into the retroperitoneum. [2] Only one to two case of tuberculous liver abscess rupturing into the peritoneum has been reported in the literature.

In our case following drainage of the abscess the patient responded well to the anti-tuberculous chemotherapy. So even though amoebic and pyogenic liver abscess are more common, the possibility of tuberculous liver abscess should always be considered if the patient has findings suggestive of active or healed tuberculosis like calcified periportal and peripancreatic lymph nodes and lung lesions. Delay in diagnosis may lead to complications, multiple operations and morbidity as rupture of abscess occurred in our case. [7] Patient may present directly with complications like peritoneum. rupture into pleura, pericardium. in bowel. Some tuberculous liver abscess may become secondarily infected.

CONCLUSION

Though tuberculous liver abscess is very rare, it should be considered as a one of the differential diagnosis for liver abscess. It's clinical diagnosis rarely made before aspiration or histopathology as it has

nonspecific clinical and imaging features and it is also rare. Delay in diagnosis may lead to complications, multiple operations and morbidity as rupture of abscess occurred in our case.

REFERENCES

- 1. Essop AR, Segal I, Posen J, Noormohammed N. Tuberculous abscess of the liver: a case report. S AfrMed J 1983; 63: 825-826.
- 2. Jain R, Sawhney S, Gupta RG, Acharya SK. Sonographic appearances and percutaneous management of primary tuberculous liver abscess. J Clin Ultrasound 1999: 27: 159-163.
- 3. Akhan O, Pringot J: Imaging of abdominal tuberculosis. EurRadiol 2002, 12:312-323.
- 4. Rahmatulla RH, Ibrahim A, Al- Rashed RS, Mayet IY. Tuberculous liver abscess: a case report and review of literature. European Journal of Gastroenterology & Hepatology 2001; 13: 437-440.
- 5. Jain VK, Mathur KC, Chadda VS et al. Tuberculous liver abscess. Indian J Chest Dis Allied Sci 1981;23: 97-99.
- Tsunoda T, Shiogoma T, Koga M et al. Tuberculous liver abscess with bronchobiliary and gastrobiliary fistulae- a case report. Surg Today 991; 21:100-104.
- 7. Flemma RJ, Anlyan WG, Durham NC. Tuberculous broncho & biliary fistula. J ThoracCardiovascSurg 1965; 49: 198-201.

How to cite this article: Dharaviaparmar P, Dave D, Vekariya M et al. A rare case of ruptured Koch's liver abscess. Int J Health Sci Res. 2016; 6(6):414-416.
